Other Pediatric Pictures

Dr Kamal El Tohami
Professor of Pediatrics

Squint

Hydrocephalus

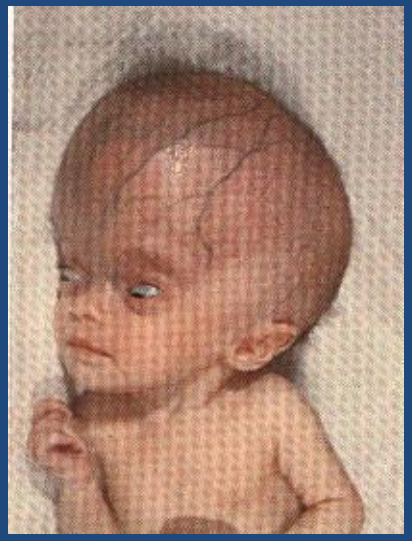

Hydrocephalus

Hydrocephalus

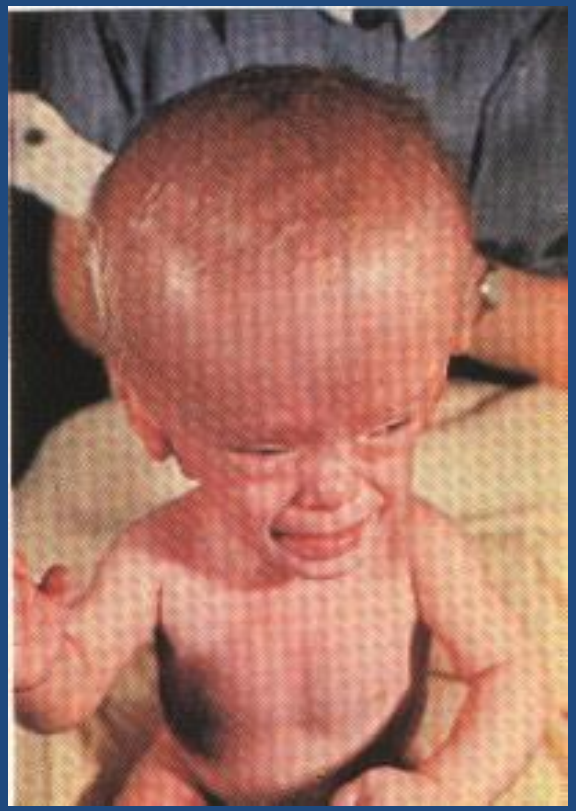

Cerebral Palsy

Cerebral Palsy

Cerebral Palsy

Microcephaly

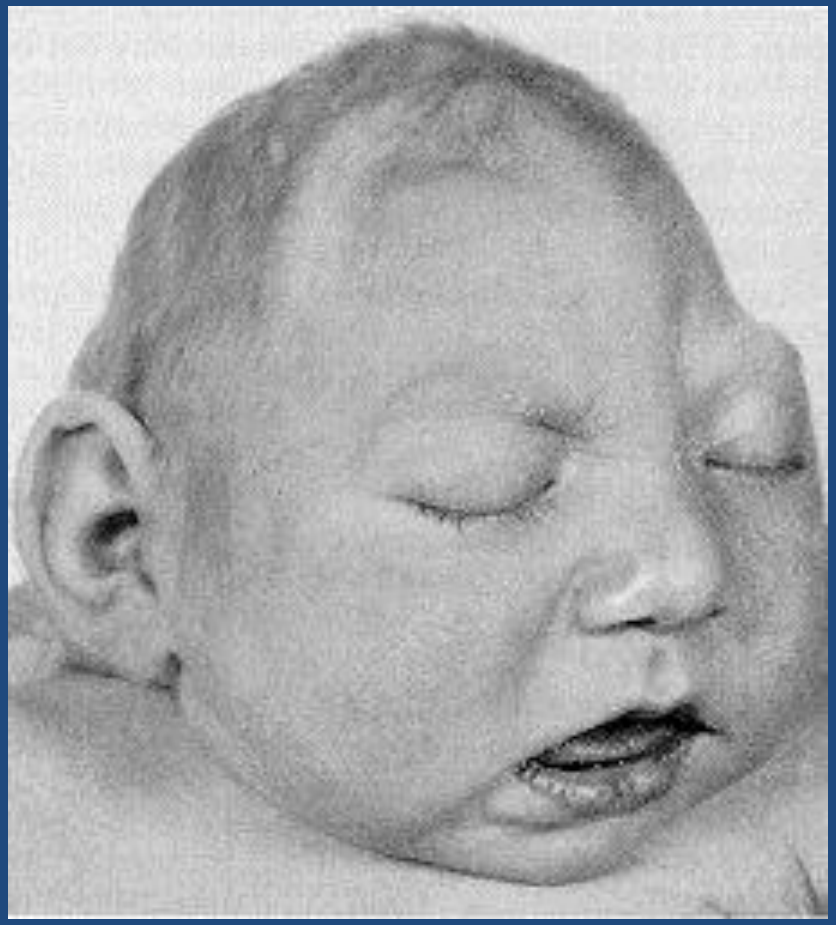

Hypotonia

Hypertonia

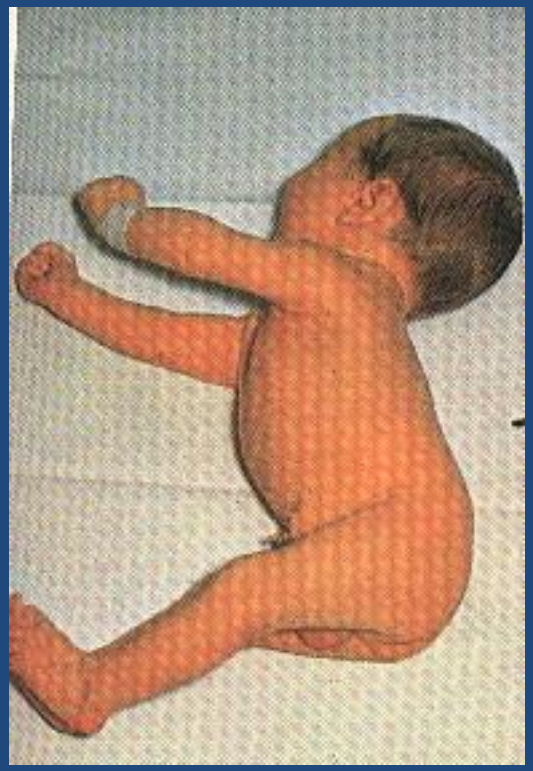

Facial Palsy

Erbe’s Palsy

3rd Nerve Palsy

Kernig’s Sign

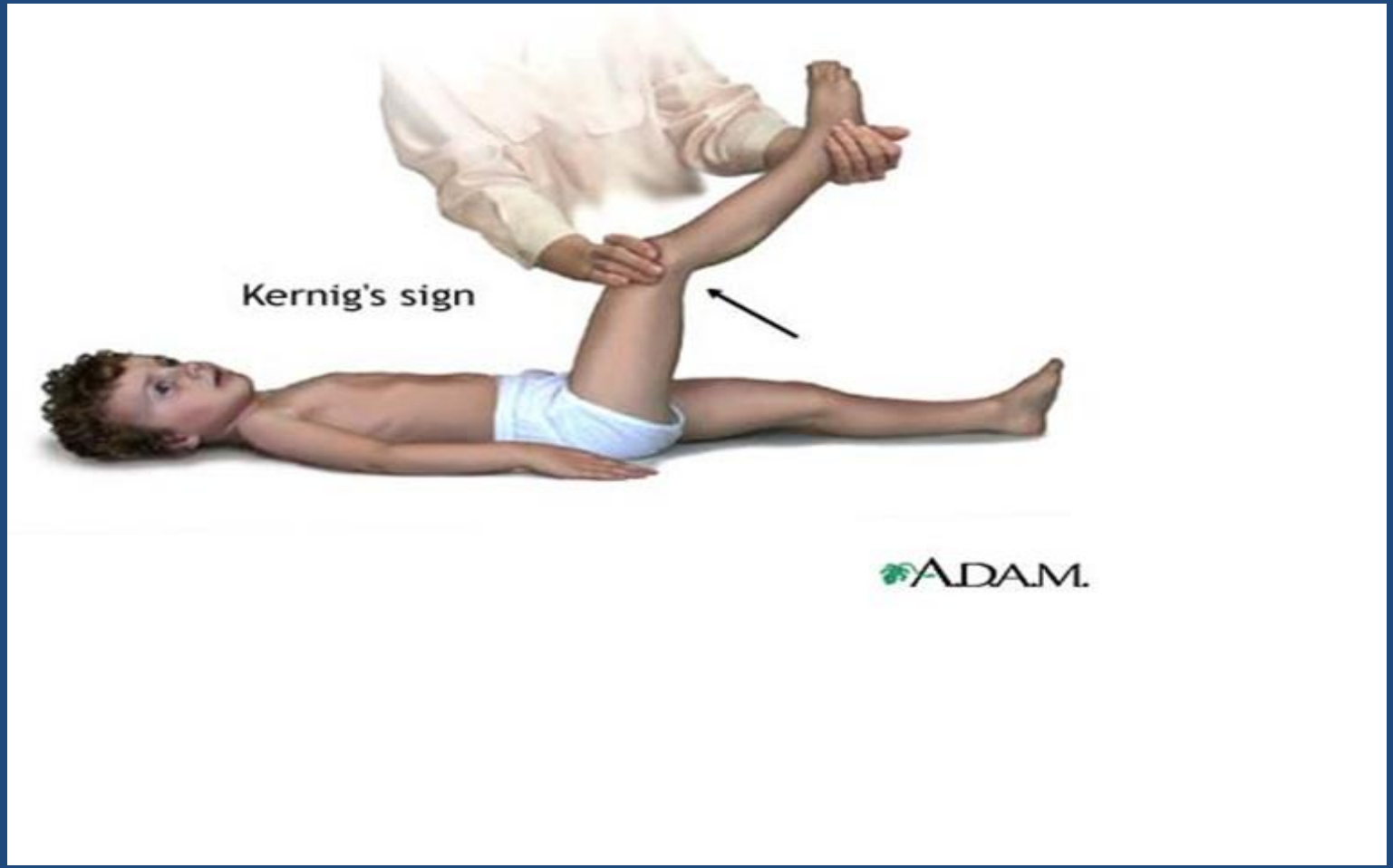

Brudzinski's Sign

Muscular Dystrophy (Gower Sign)

Winging of the Scapula

Edema

Ascites

Nephrotic Syndrome

Hypothyroidism

Cretin

Mucopoly saccaridosis

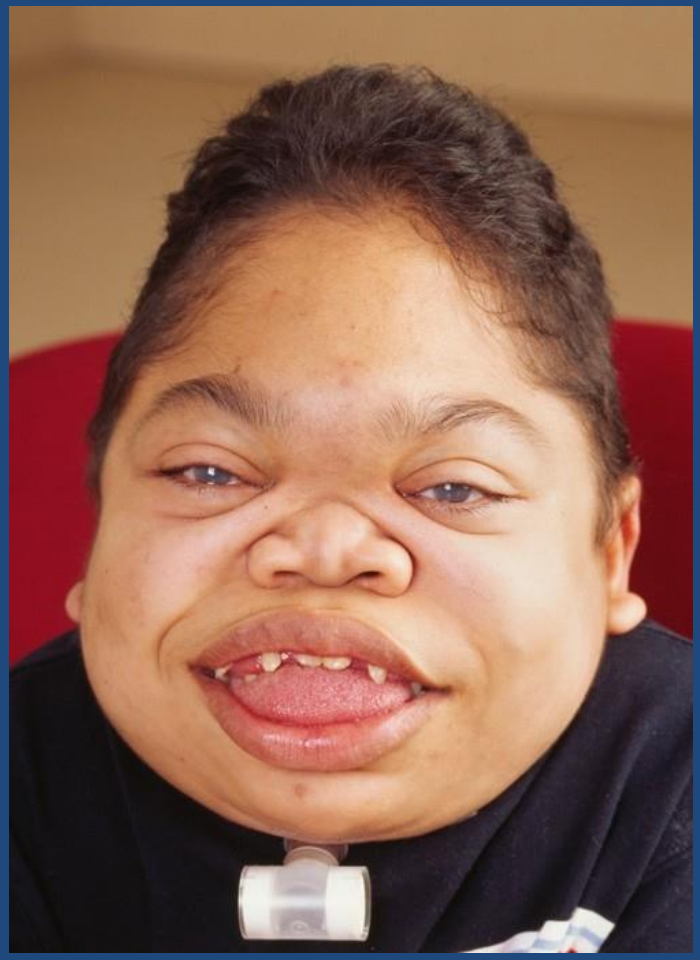

Cushioned Face

Crushing

Respiratory Distress

Peak Flow meter

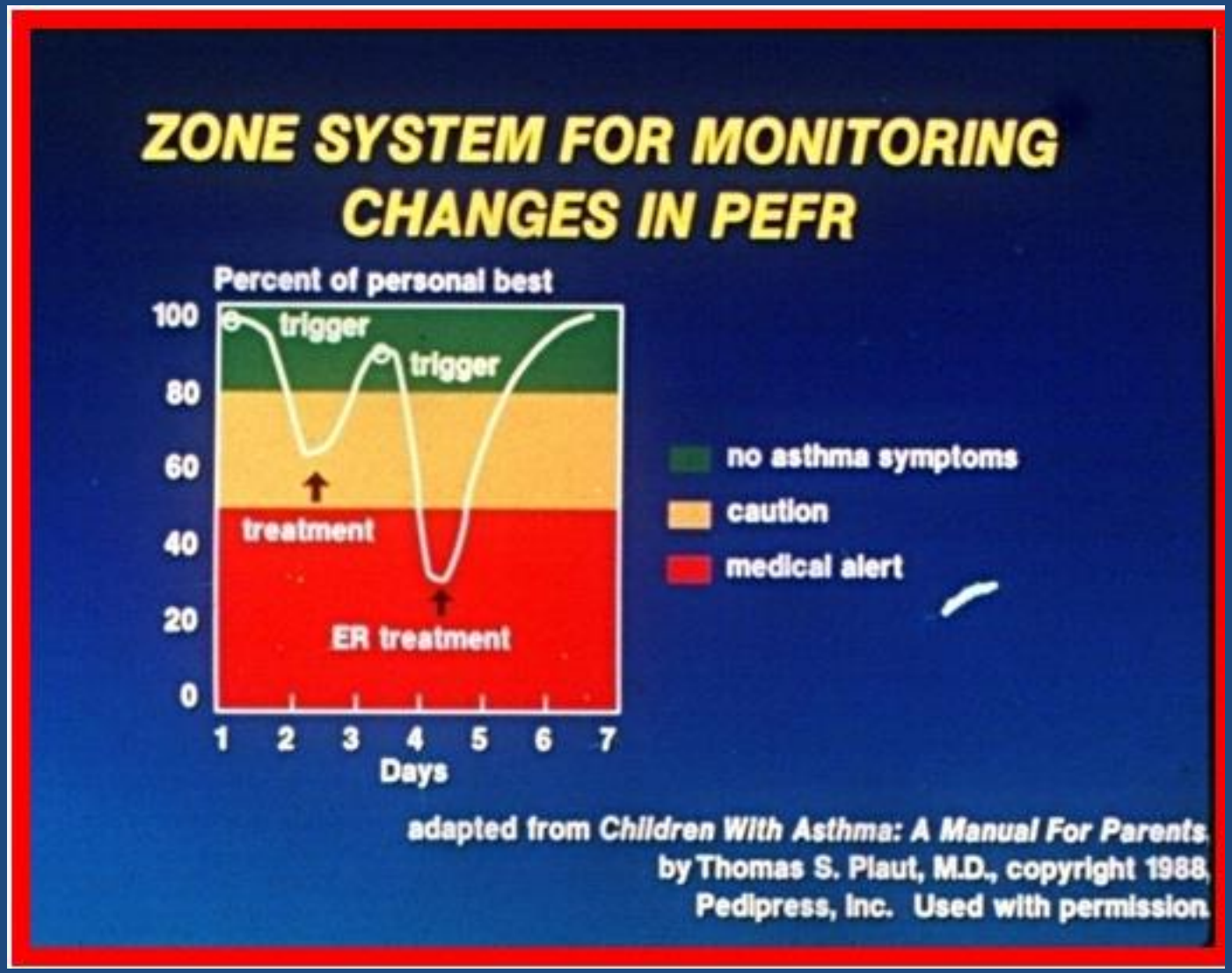

Peak Flow meter

Allergic Rhinitis

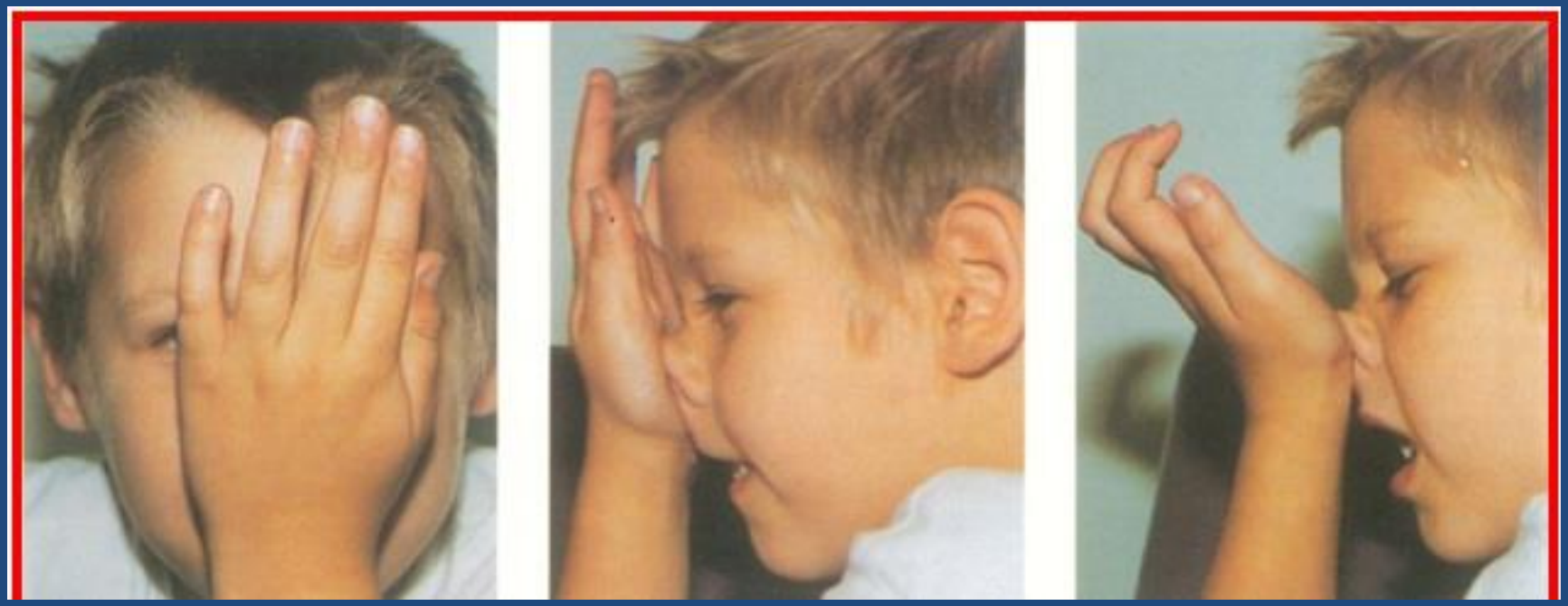

Eczema

Millia

Corneal Opacity